

Web device for direct percutaneous puncture of the left vertebral artery.

- Victor Torres.
- Manuel Patiño
- Jorge Mutis
- Jeickson Vergara.
- Felipe Pelaez.
- Margarita Cardozo.
- Boris Pabon.

PACIENTE DE 70 AÑOS MASCULINO
CEFALEA INTENSA

SOMNOLIENTO
DESORIENTADO

SE SOSPECHA PATOLOGÍA PULMONAR
INFECCIOSA

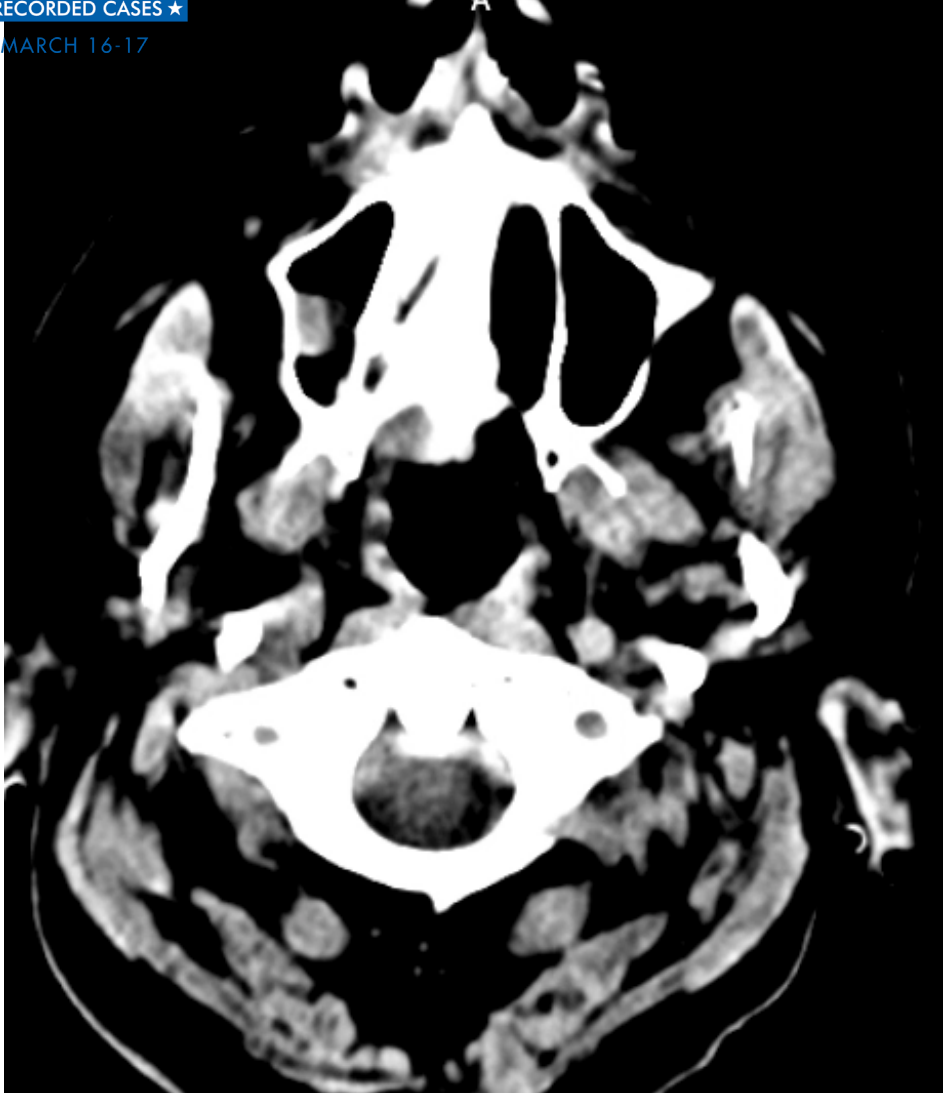

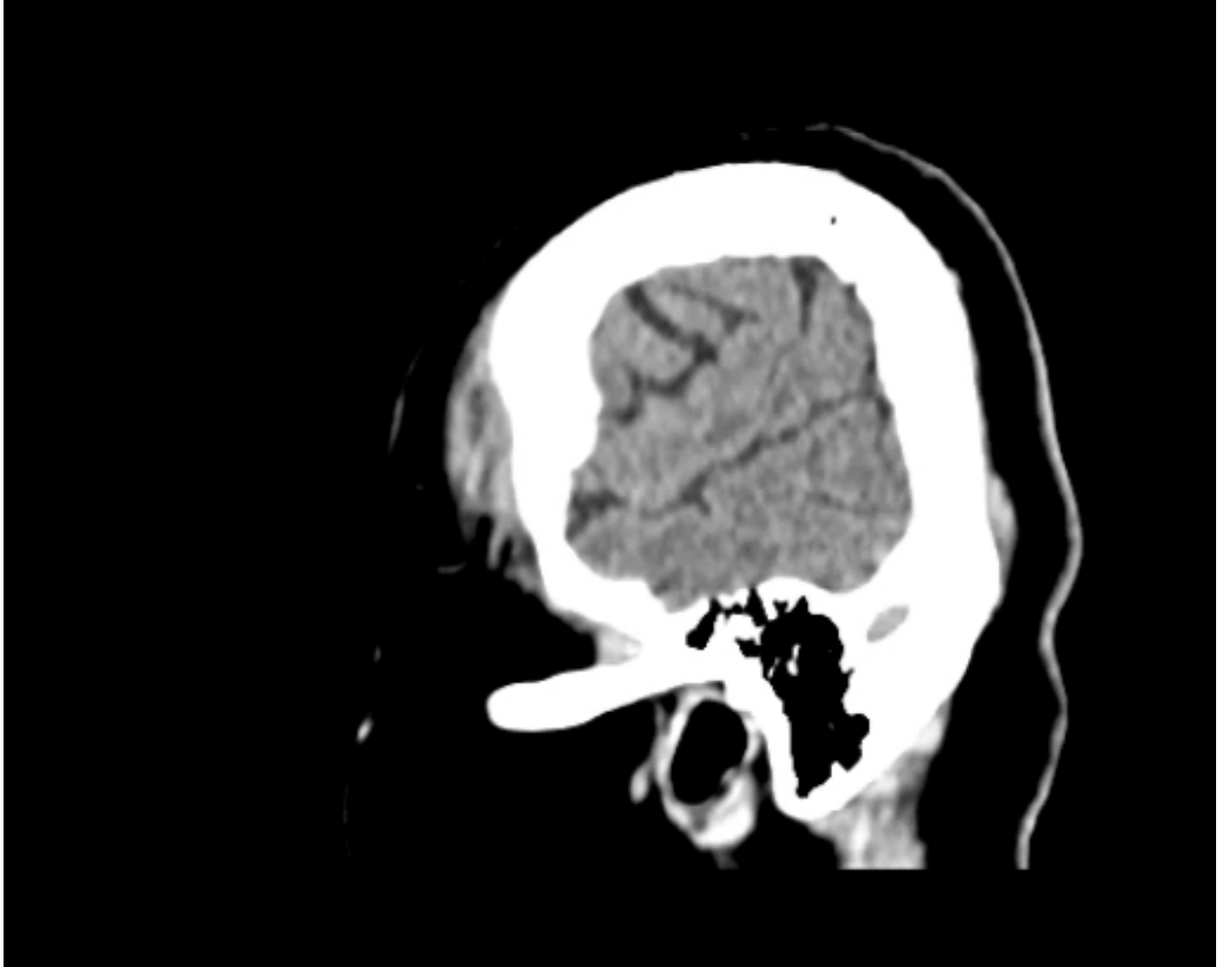

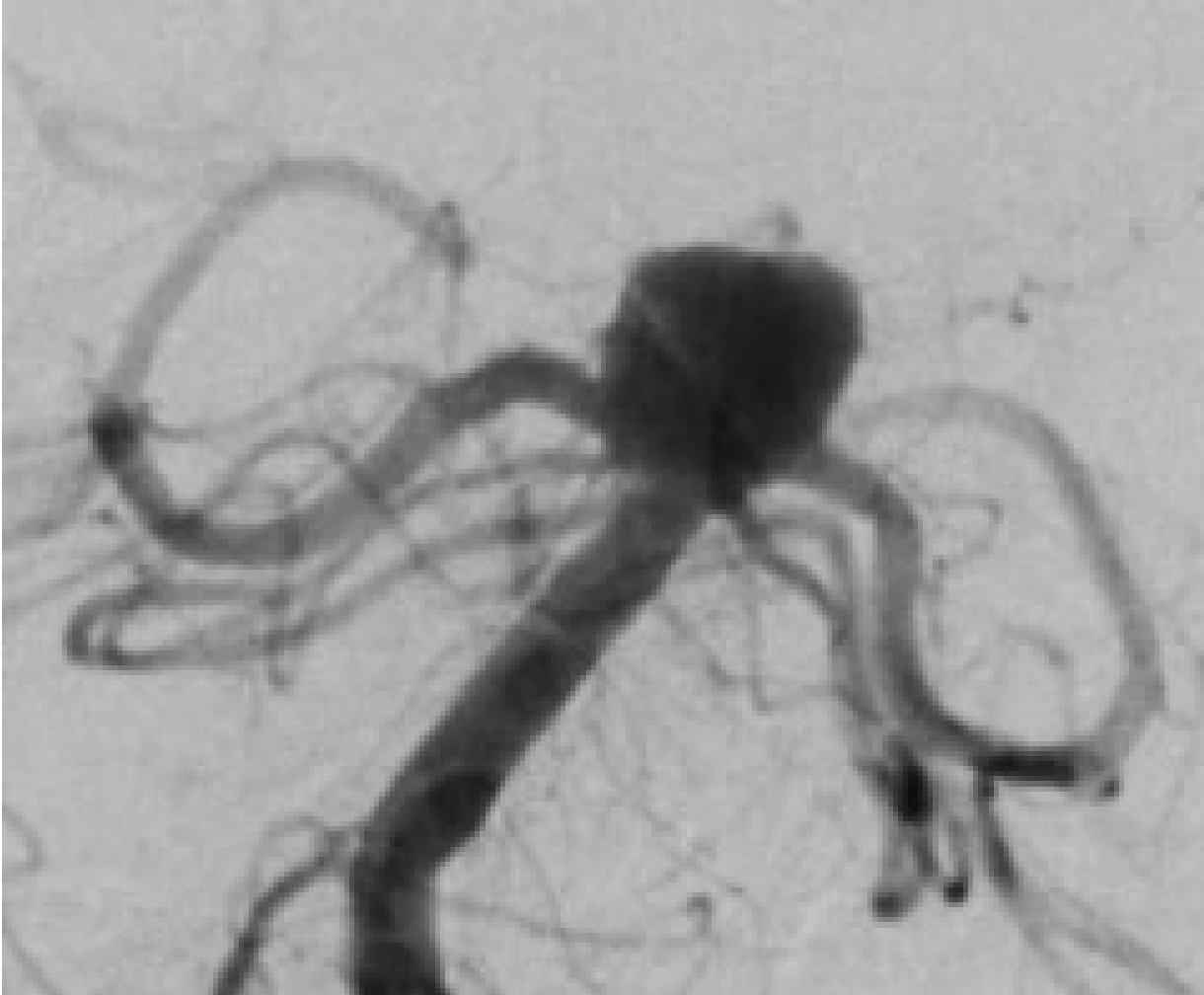

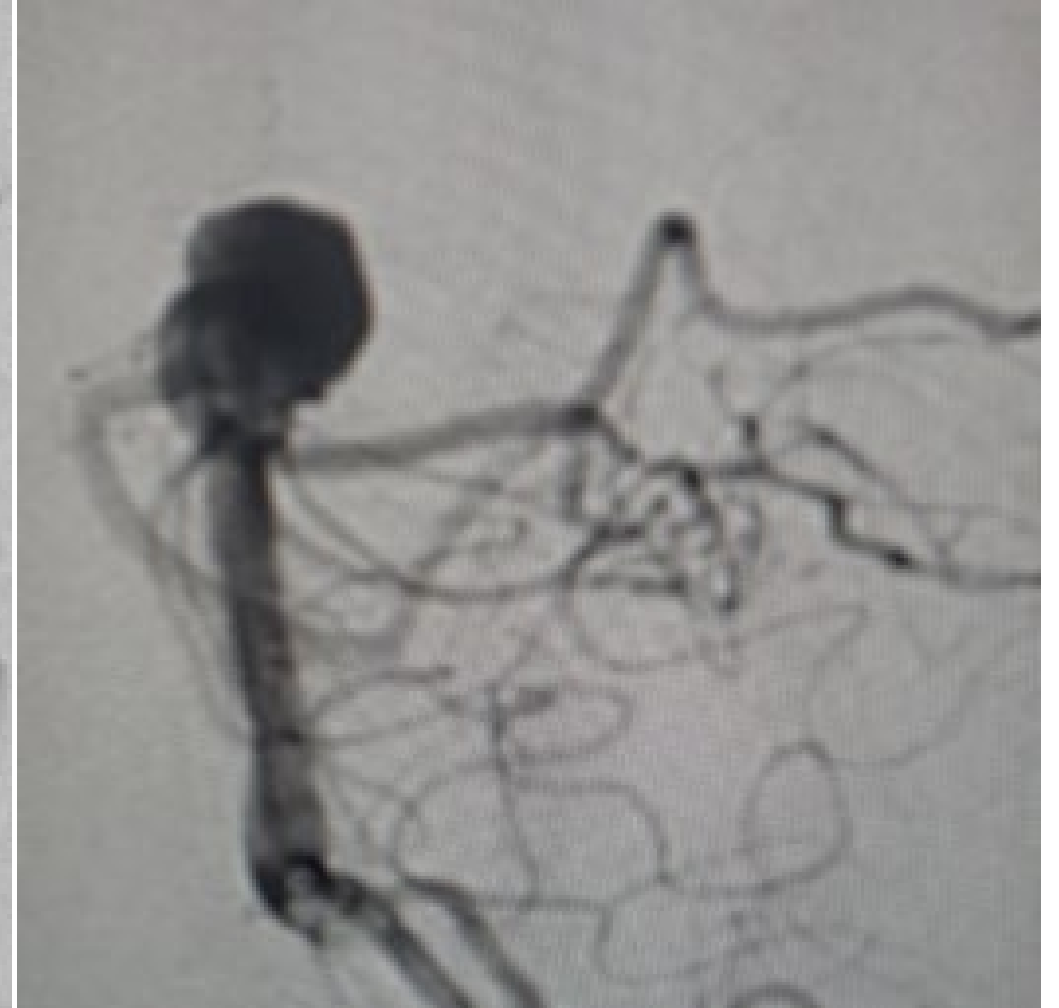

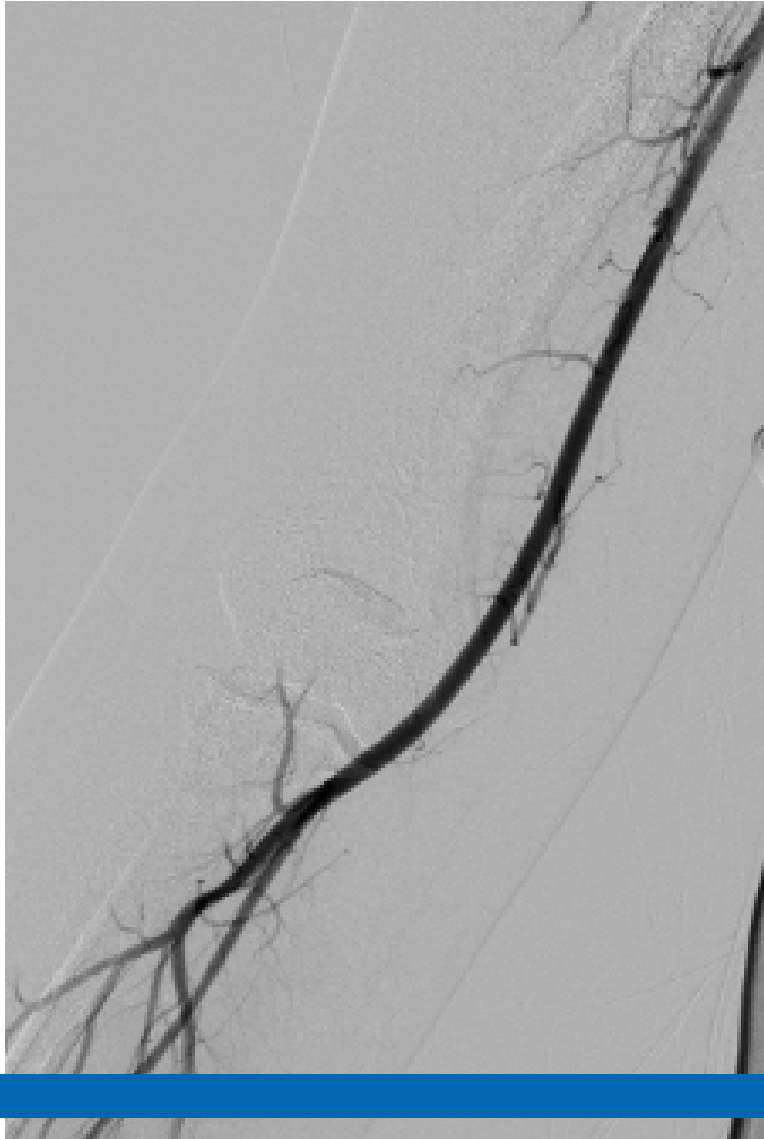

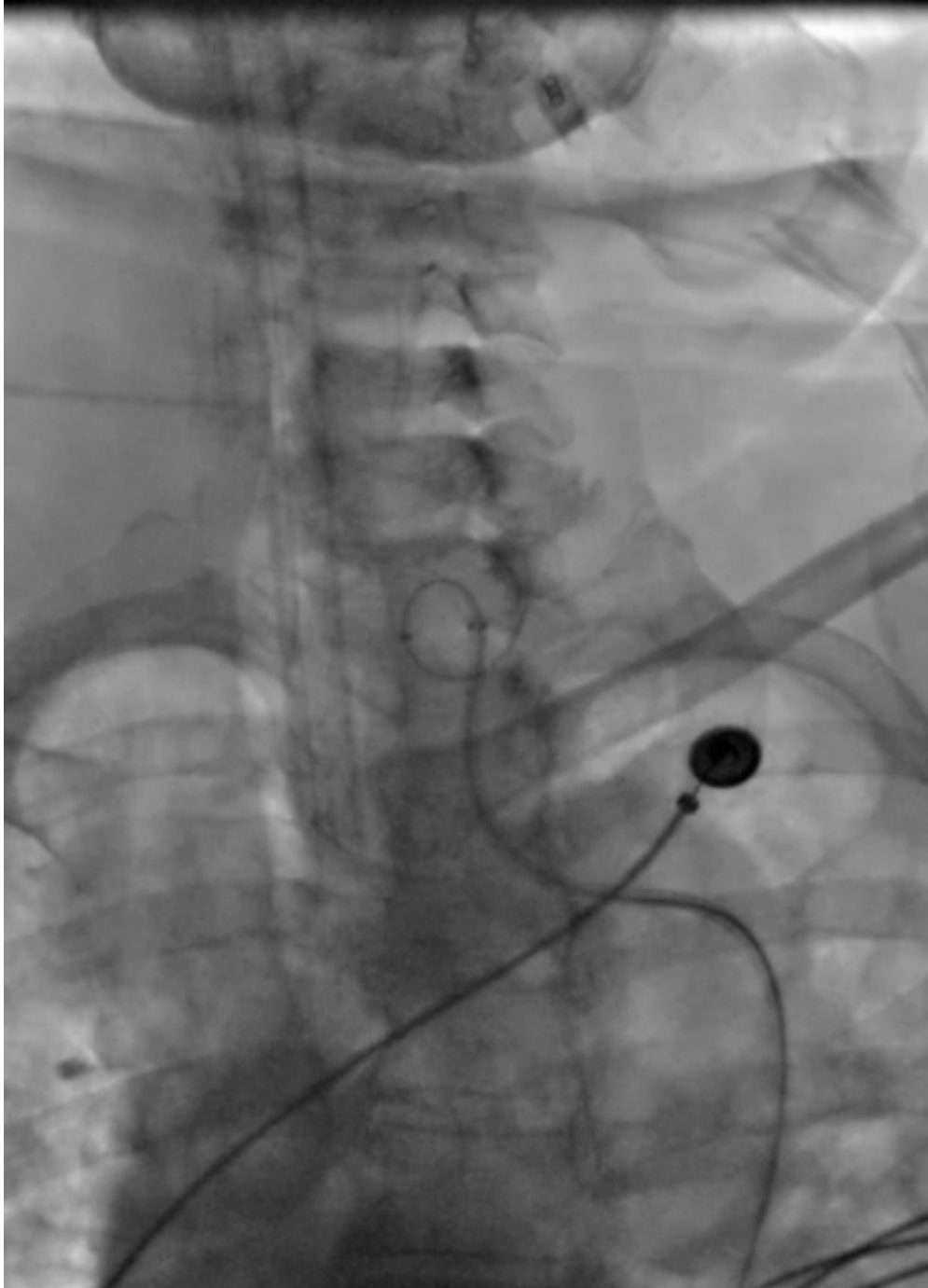

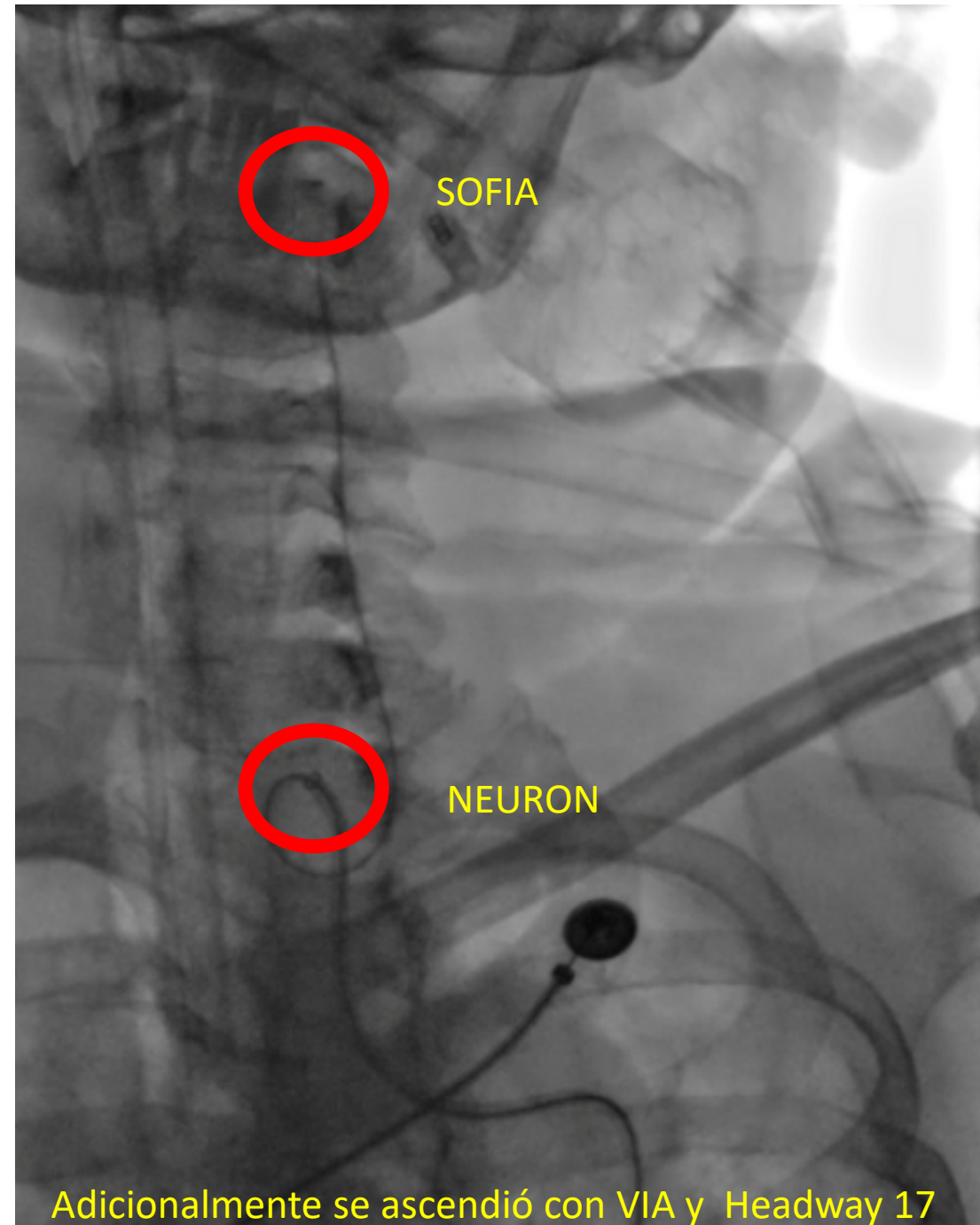

Adicionalmente se ascendió con VIA y Headway 17

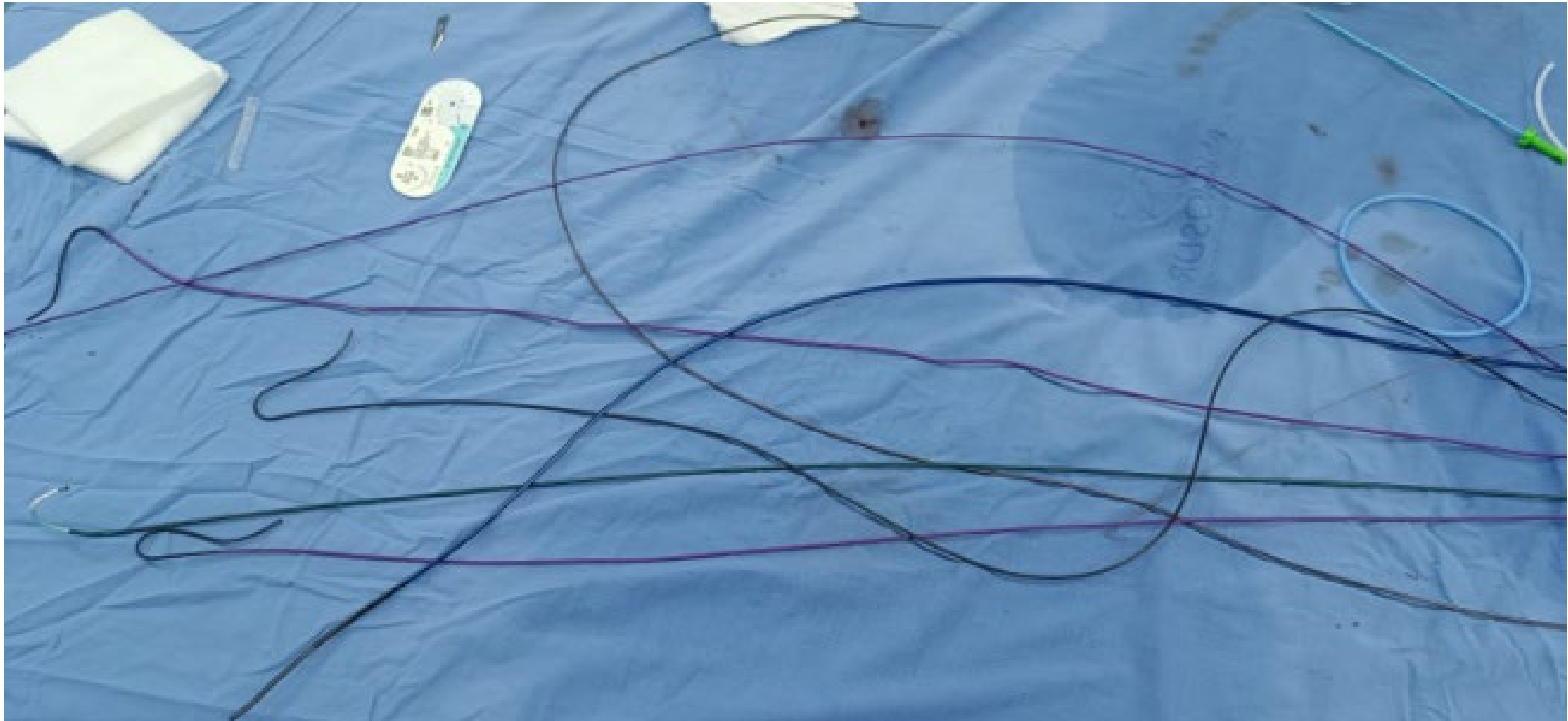

LINNC
AMERICAS 2023
SEMINAR
★ RECORDED CASES ★
MARCH 16-17

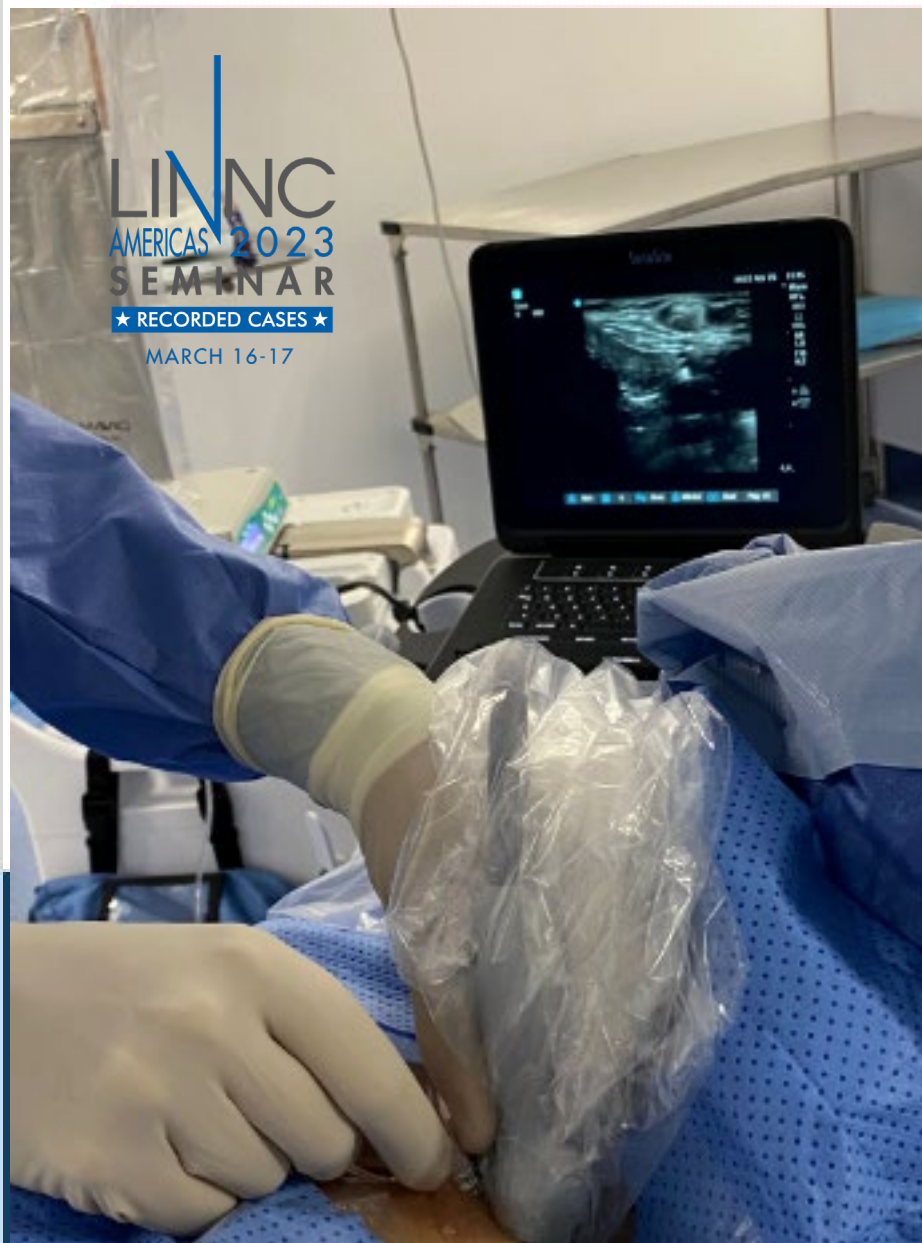

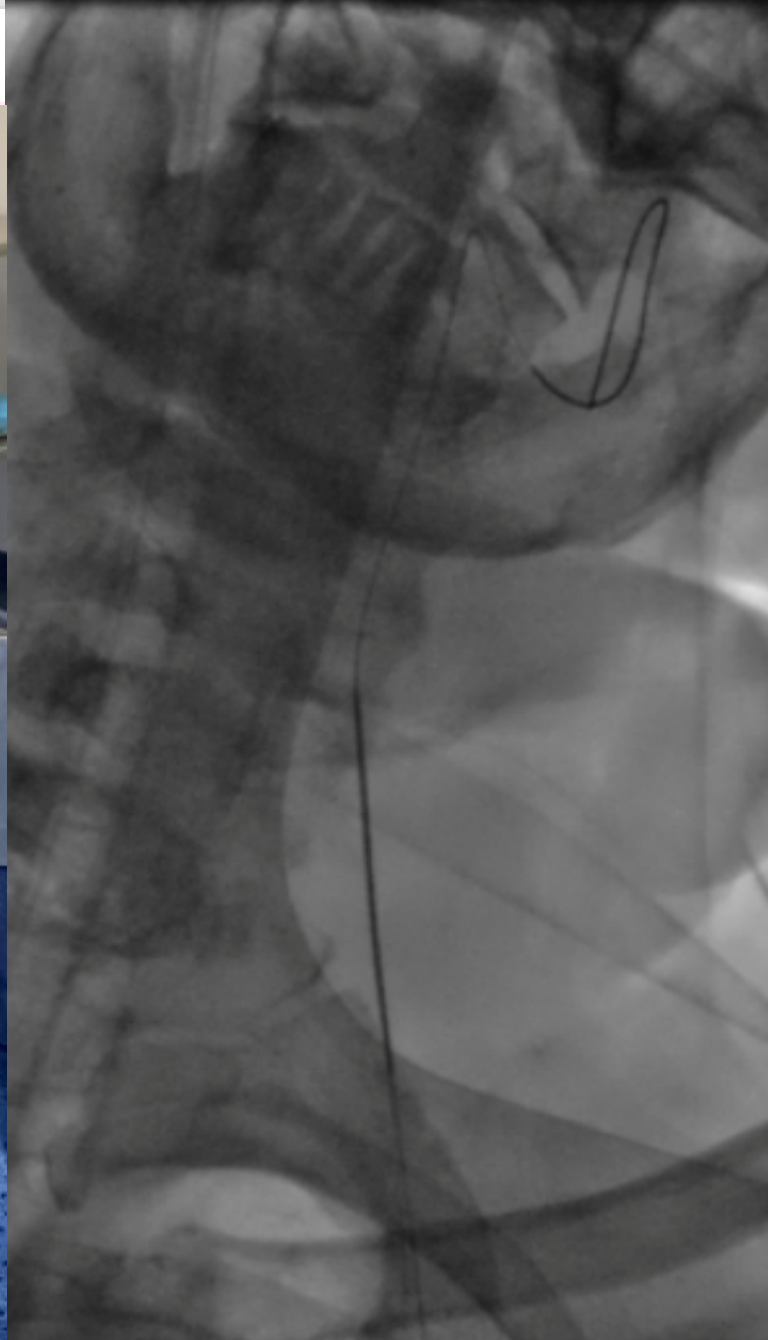

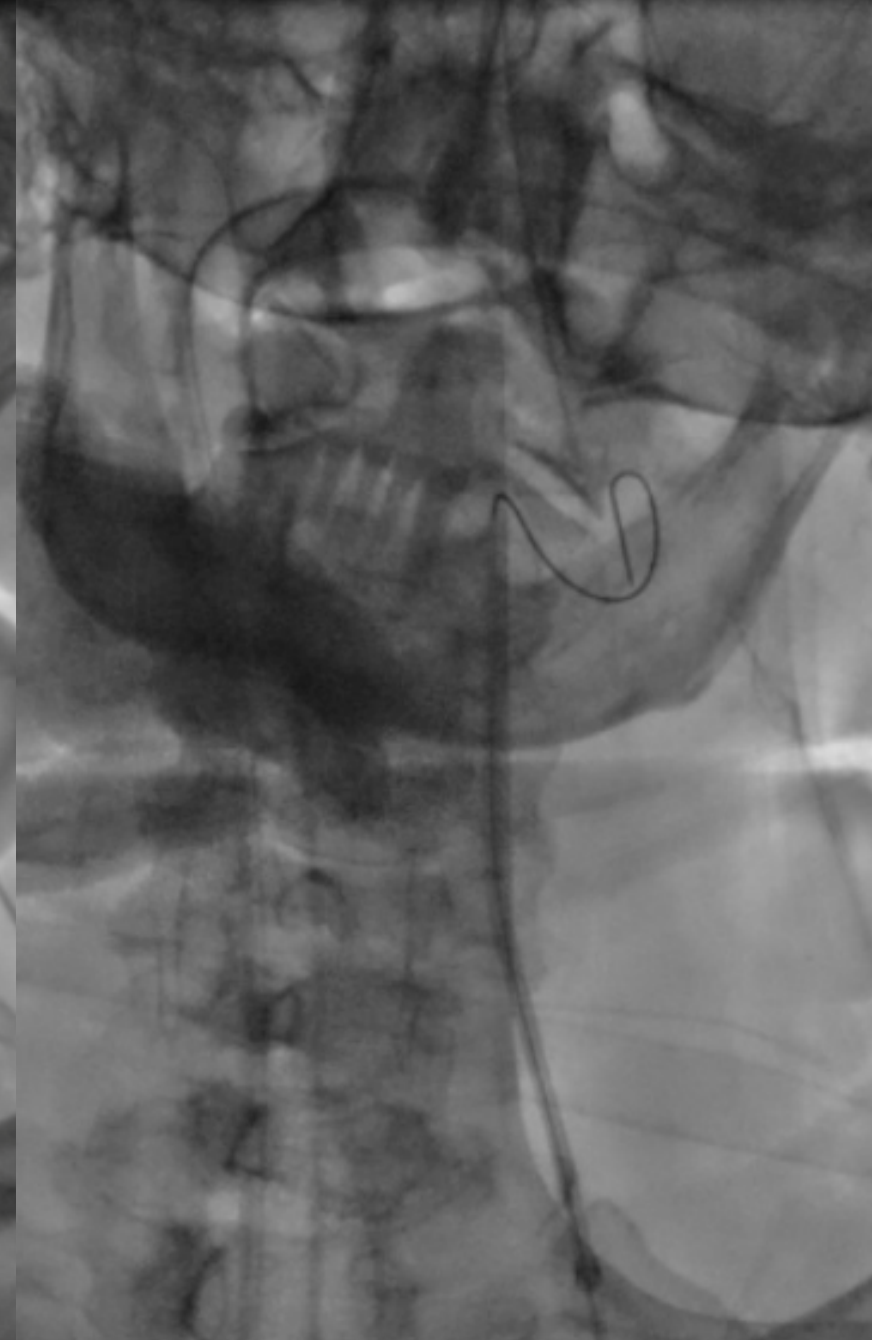

MARCH 16-17

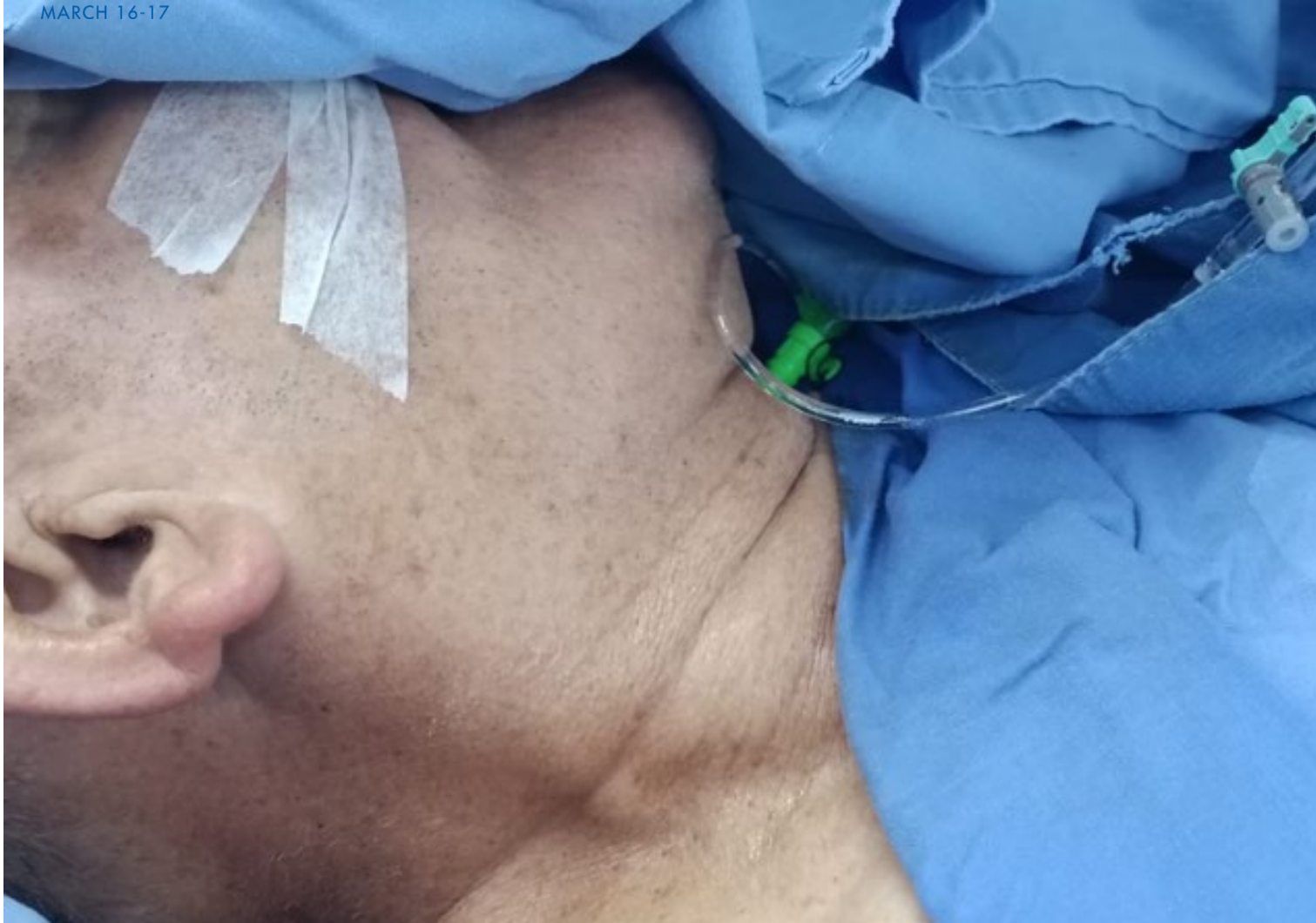

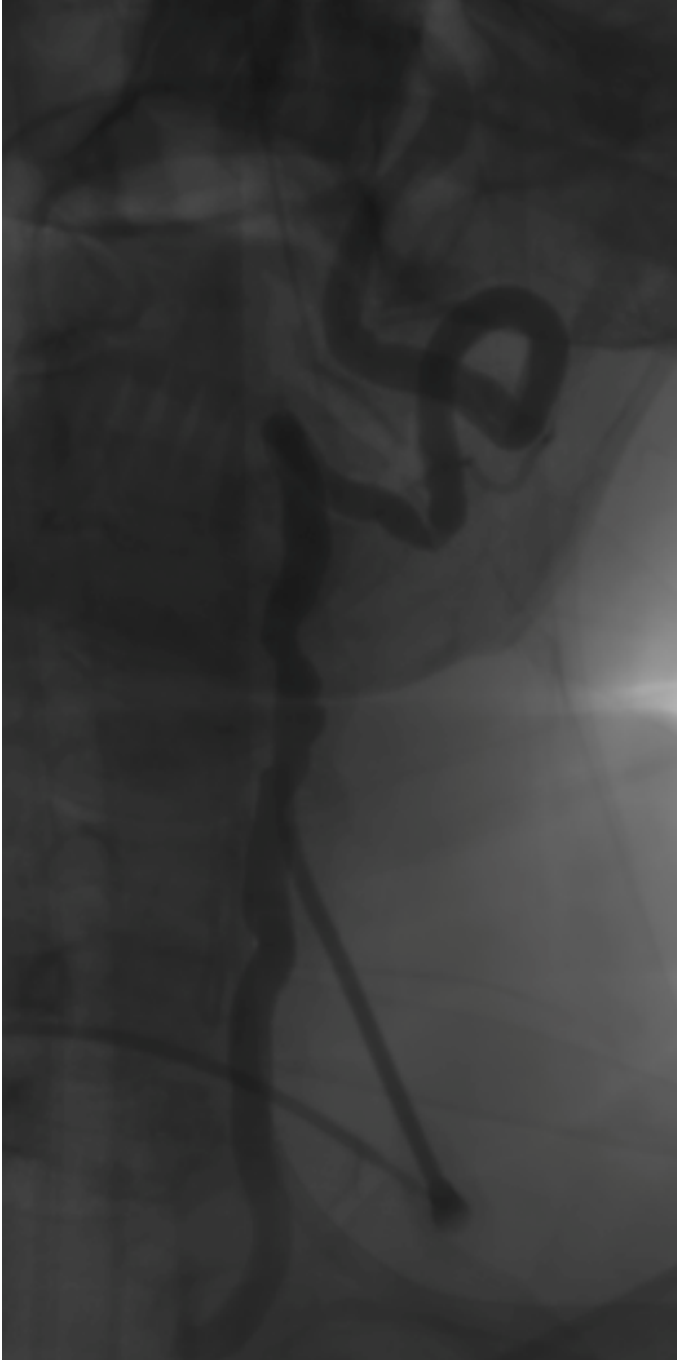

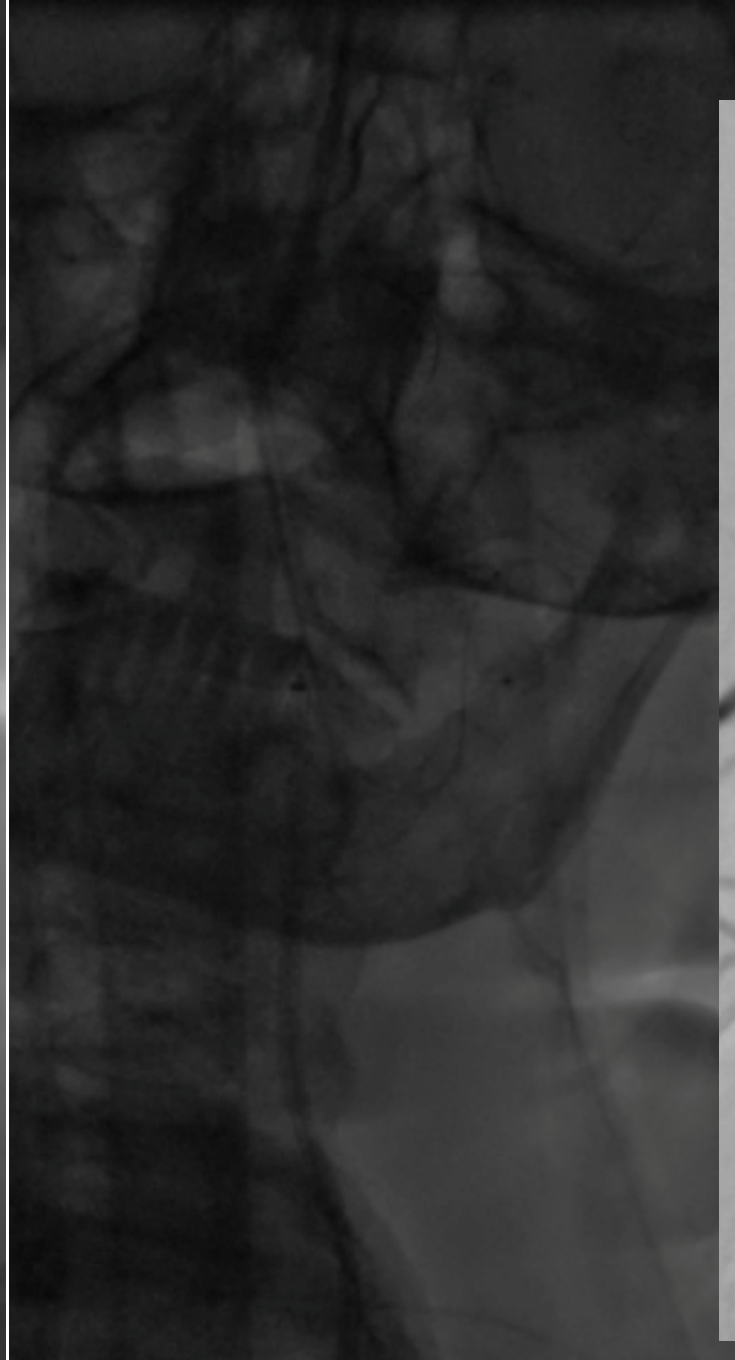

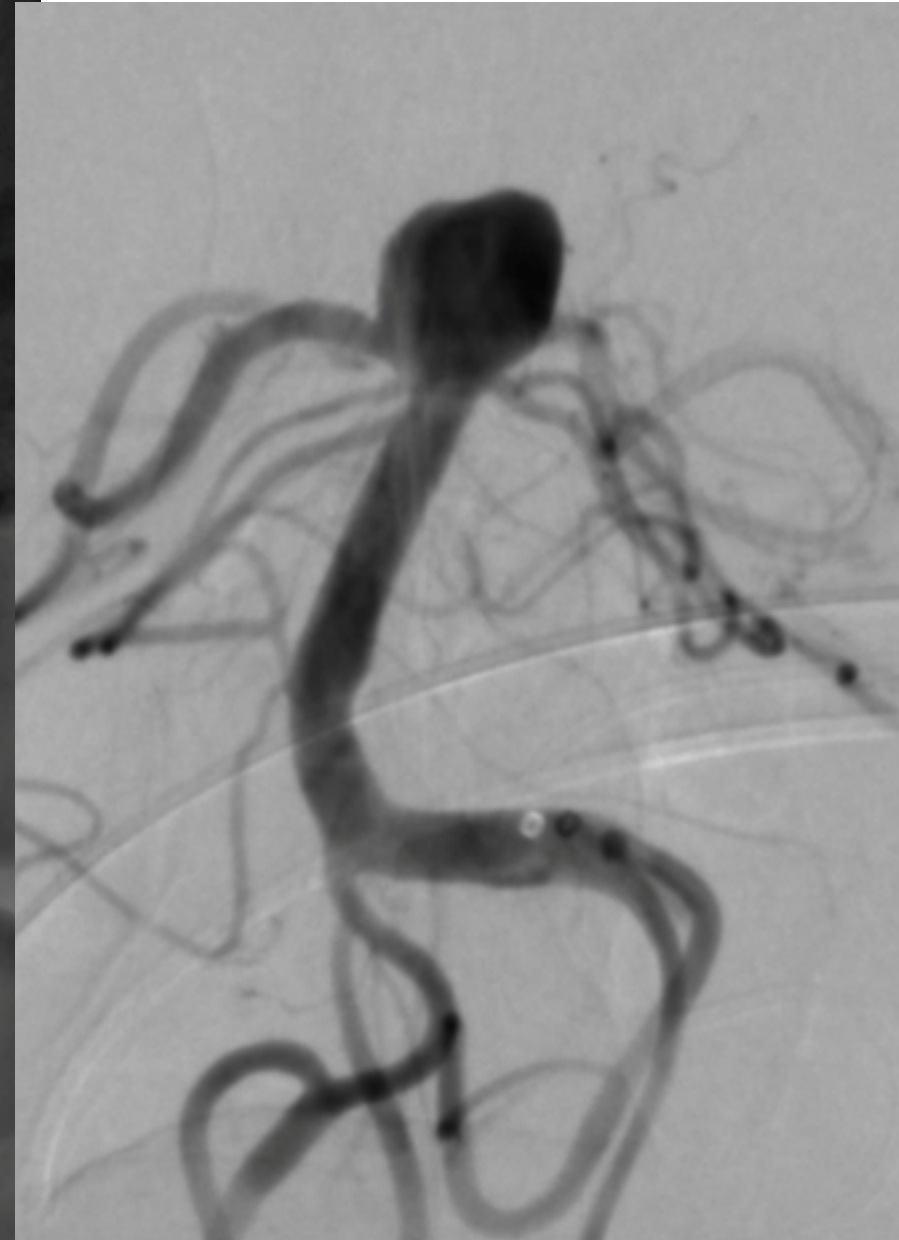

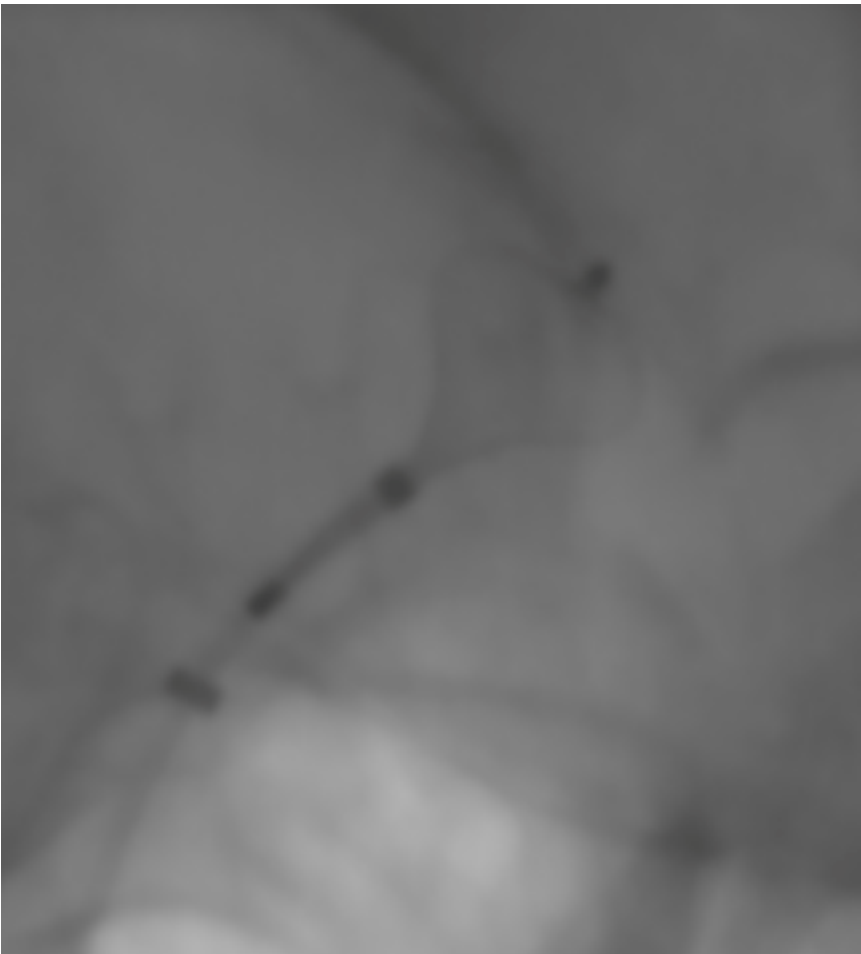

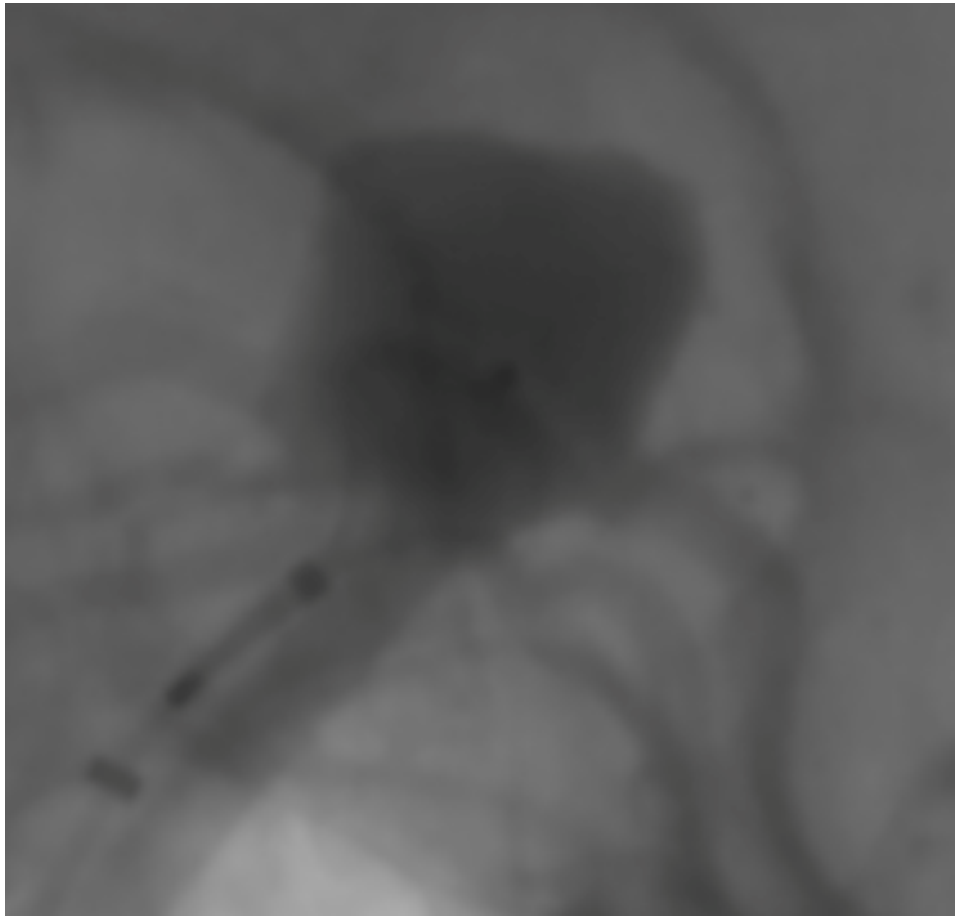

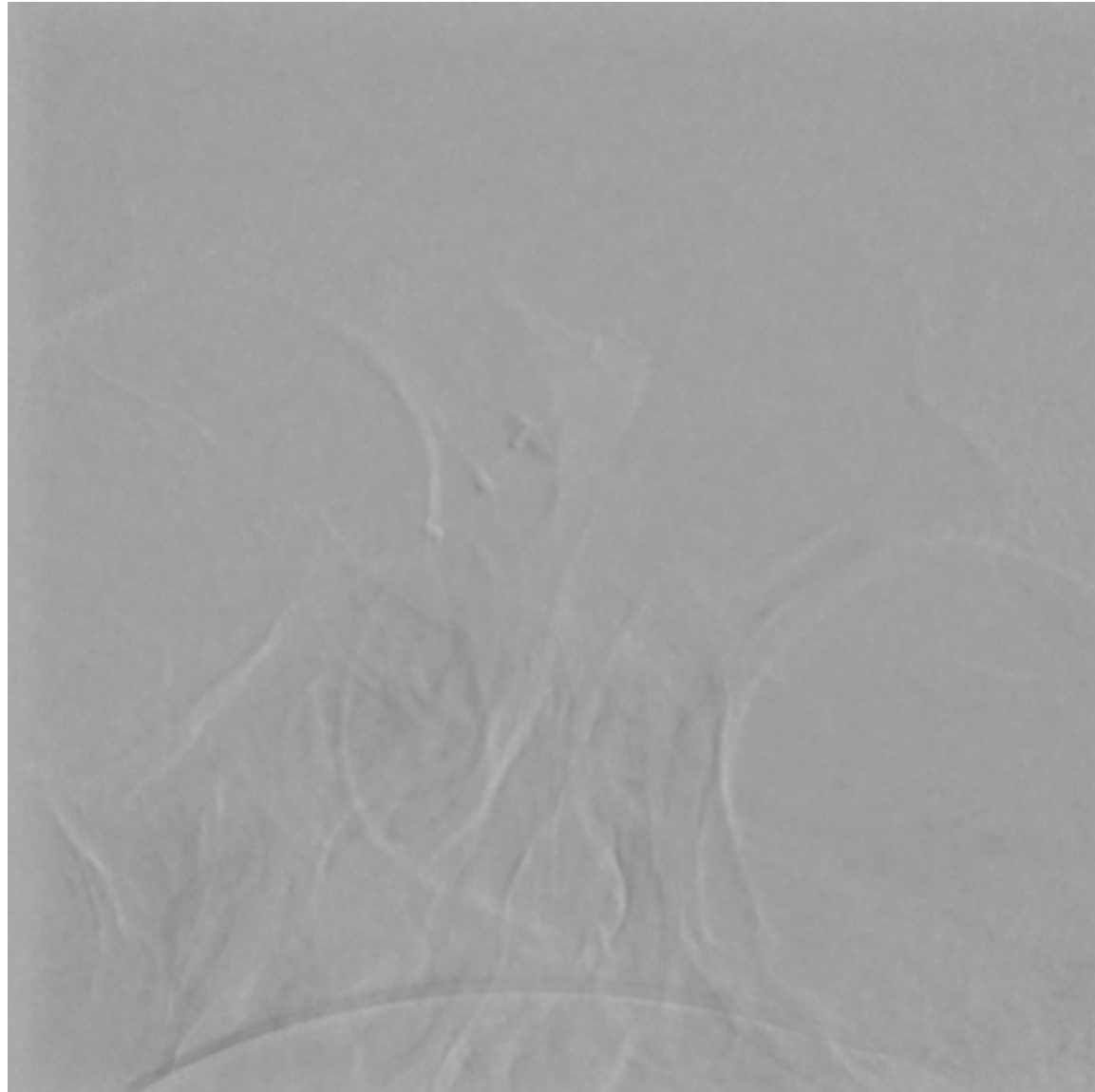

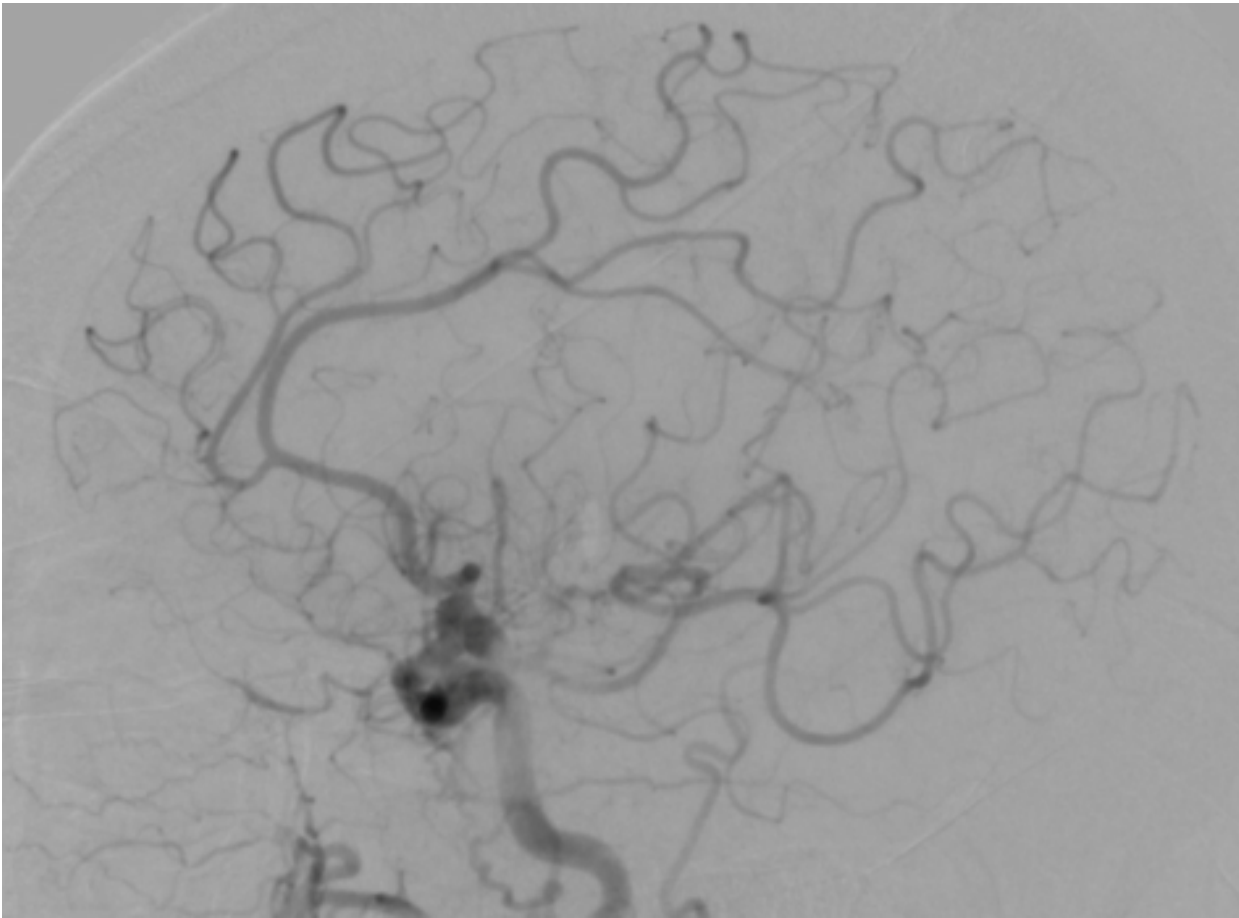

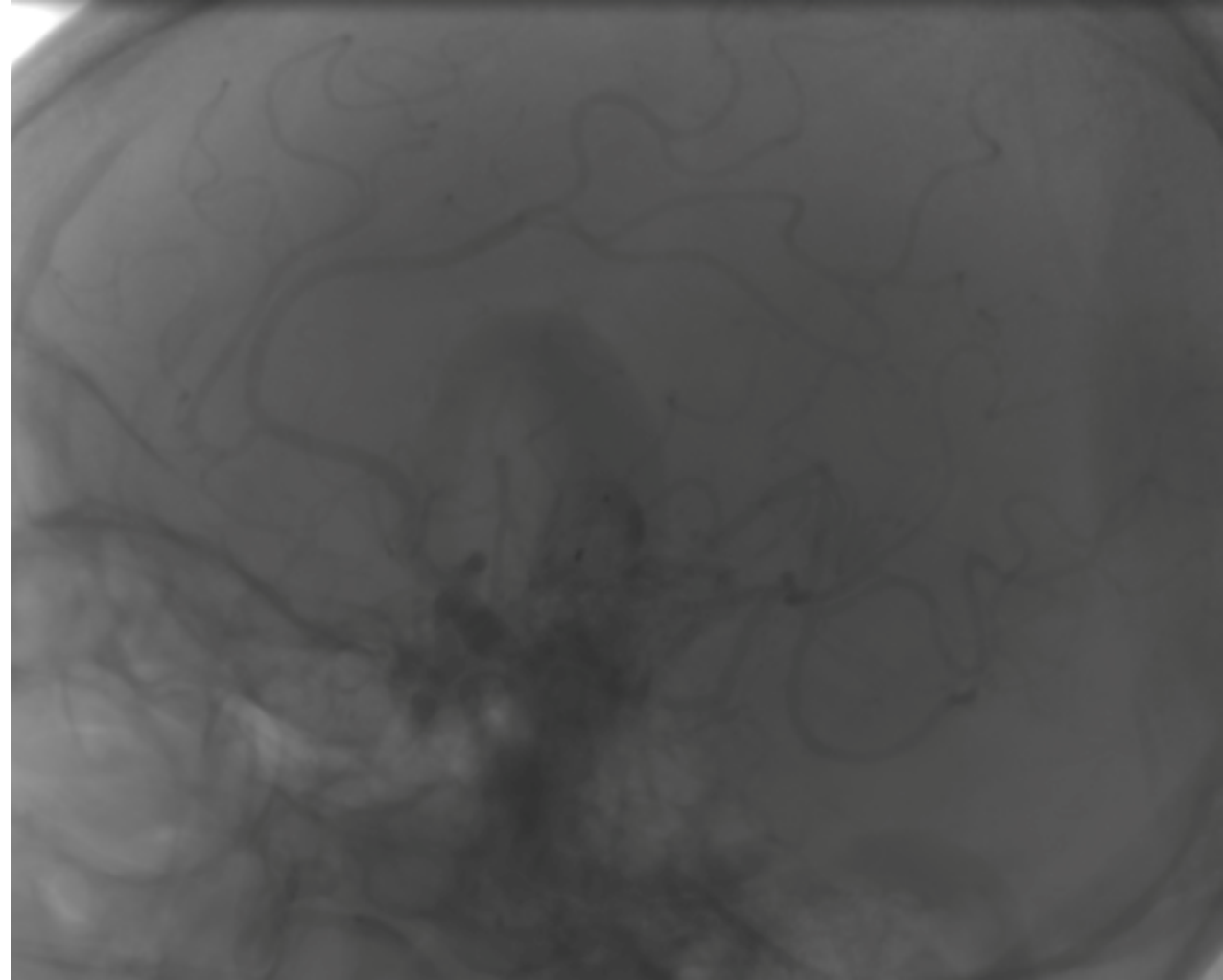

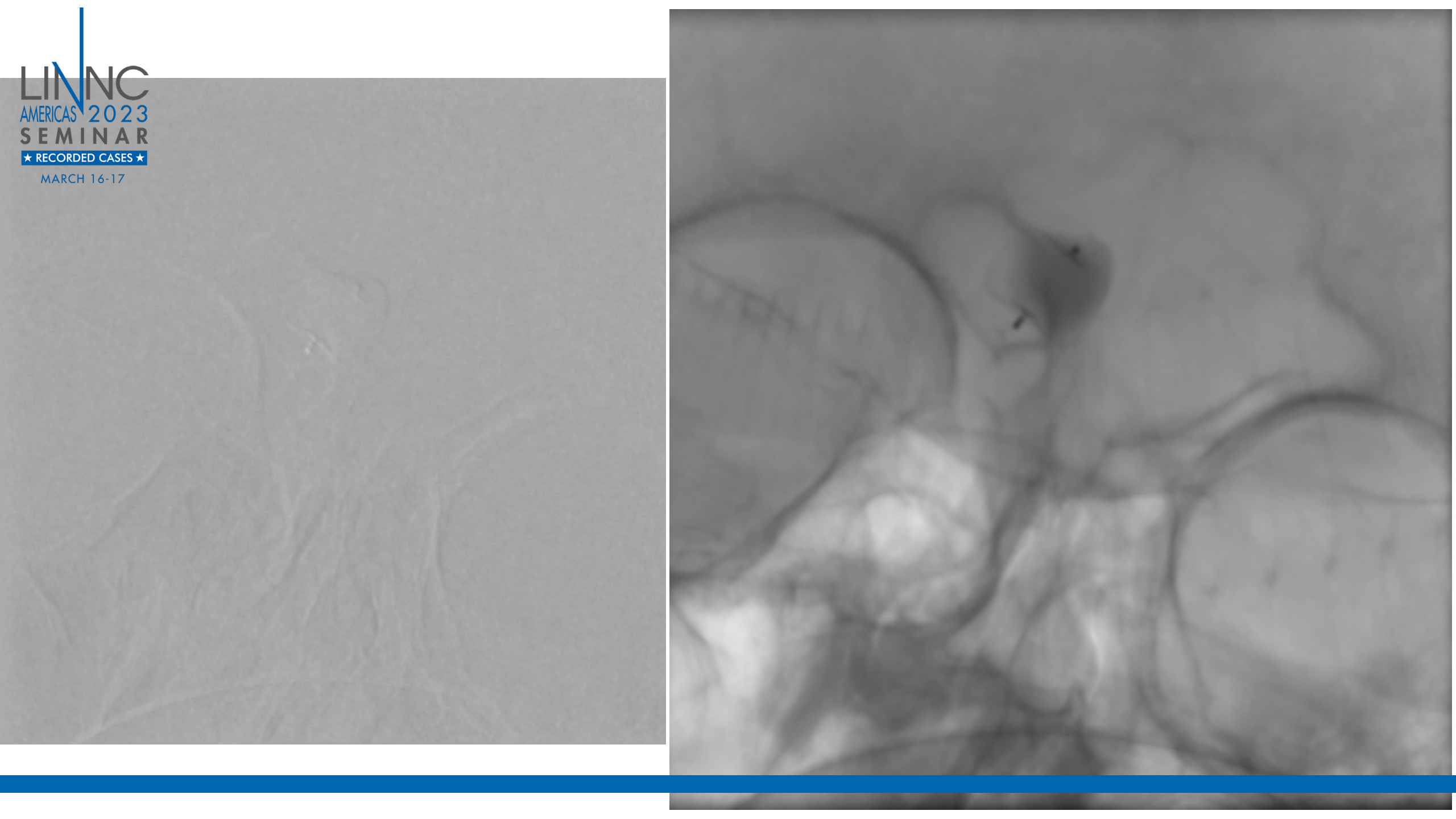

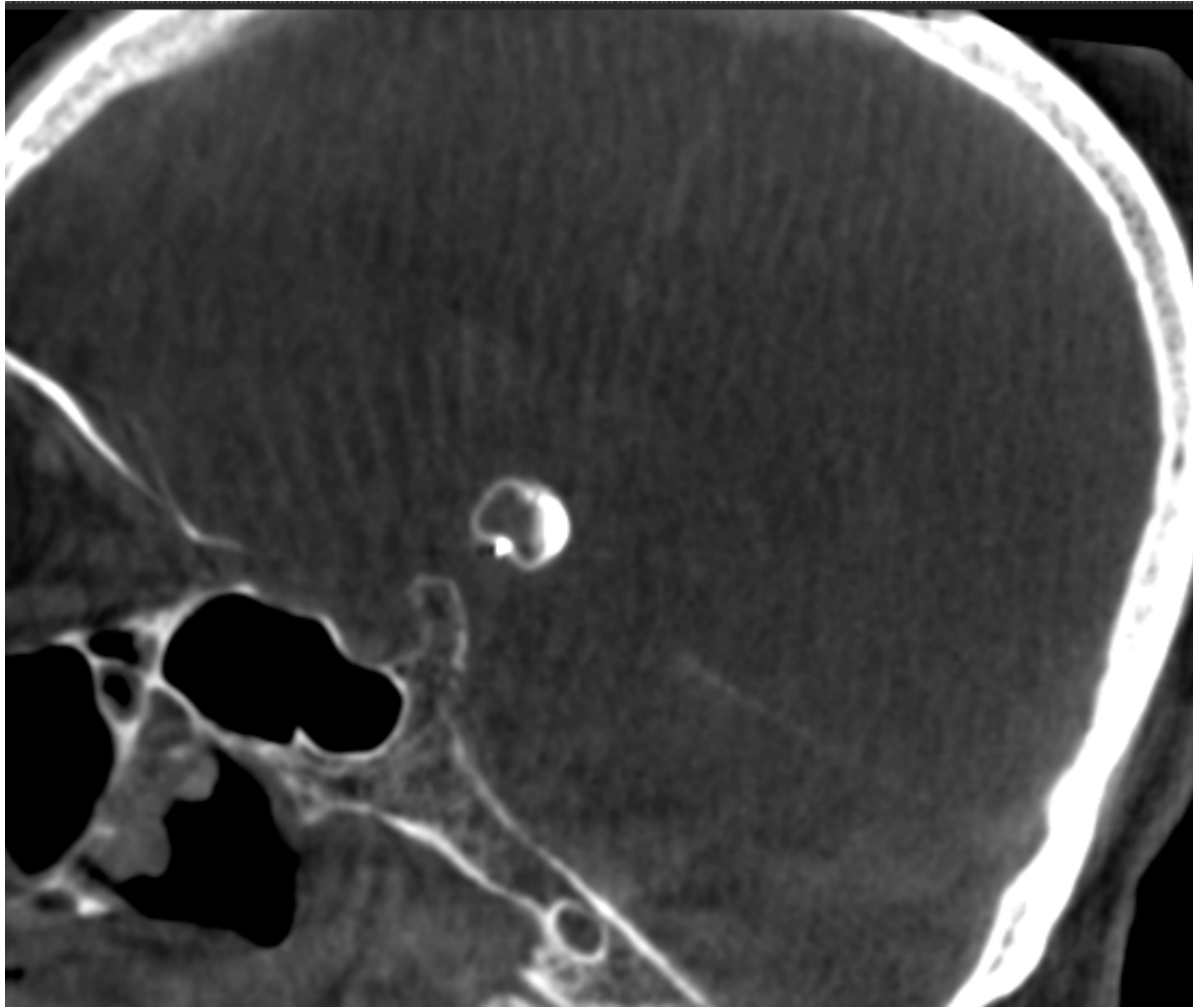

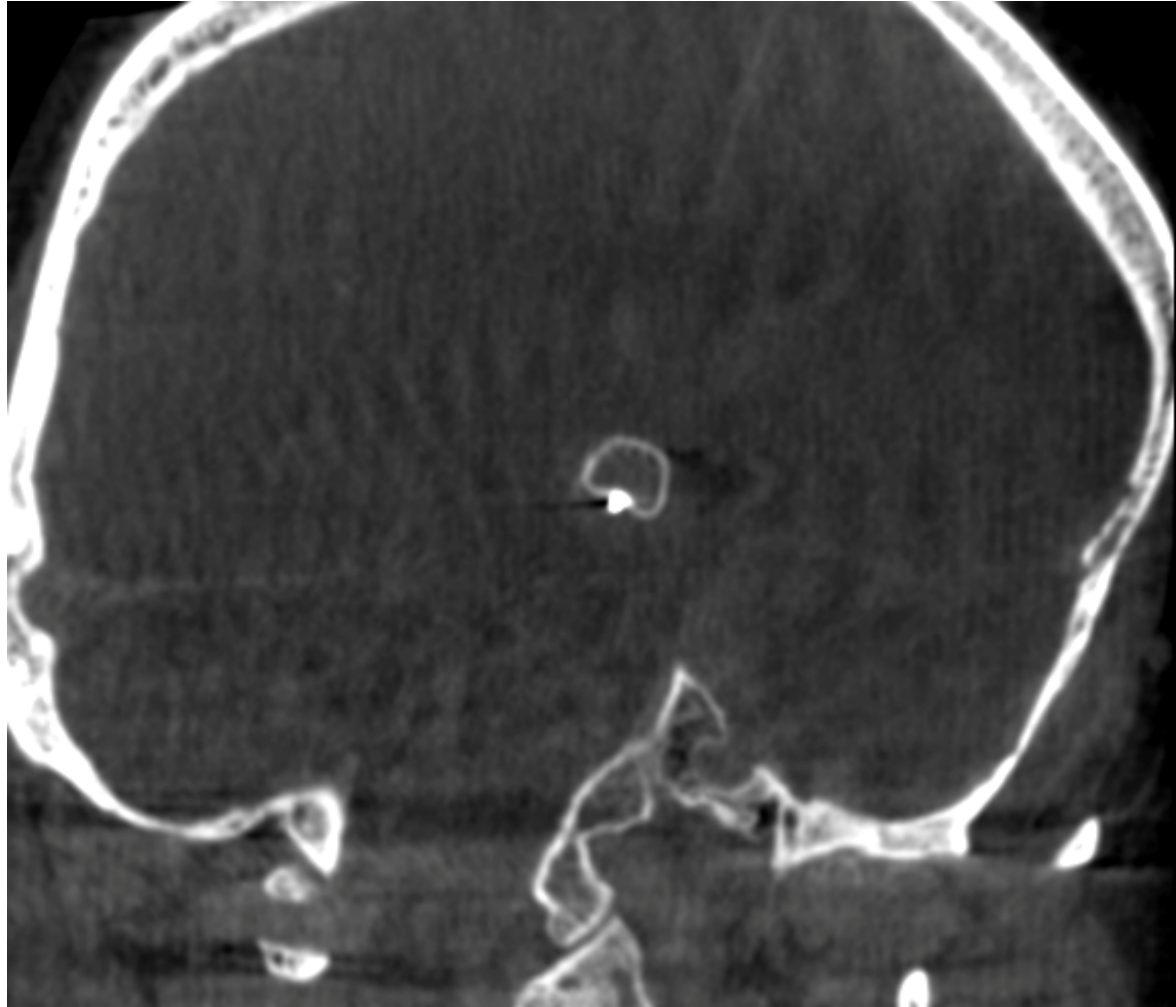

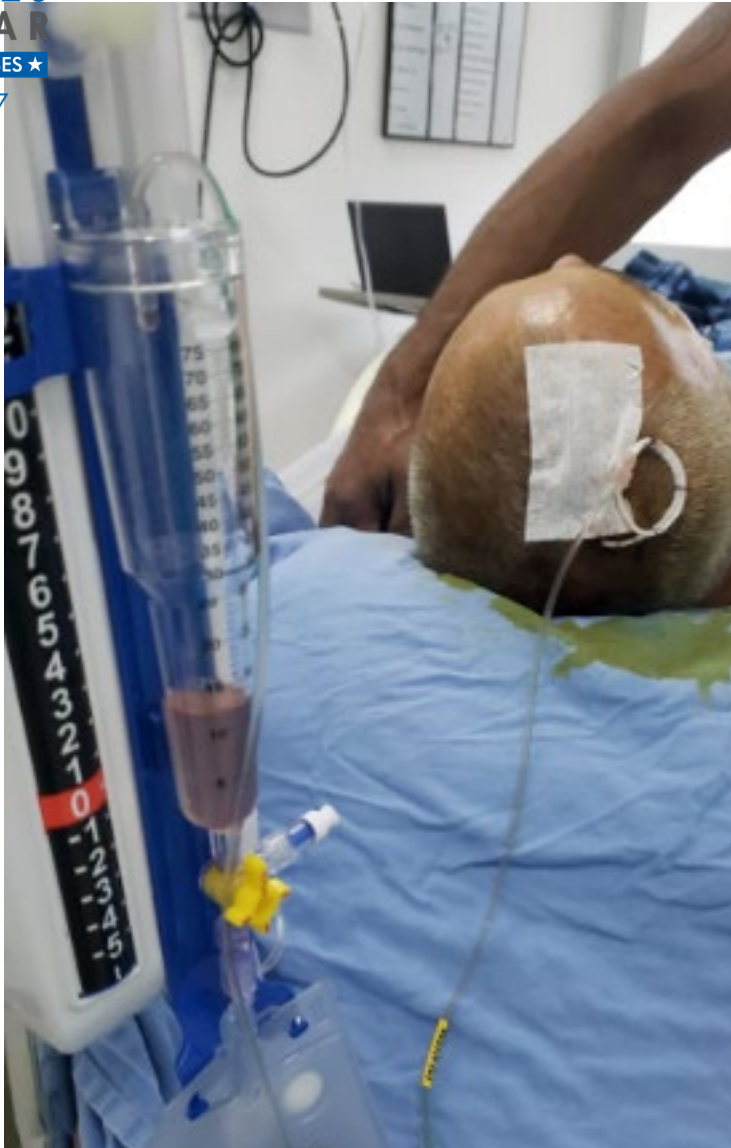

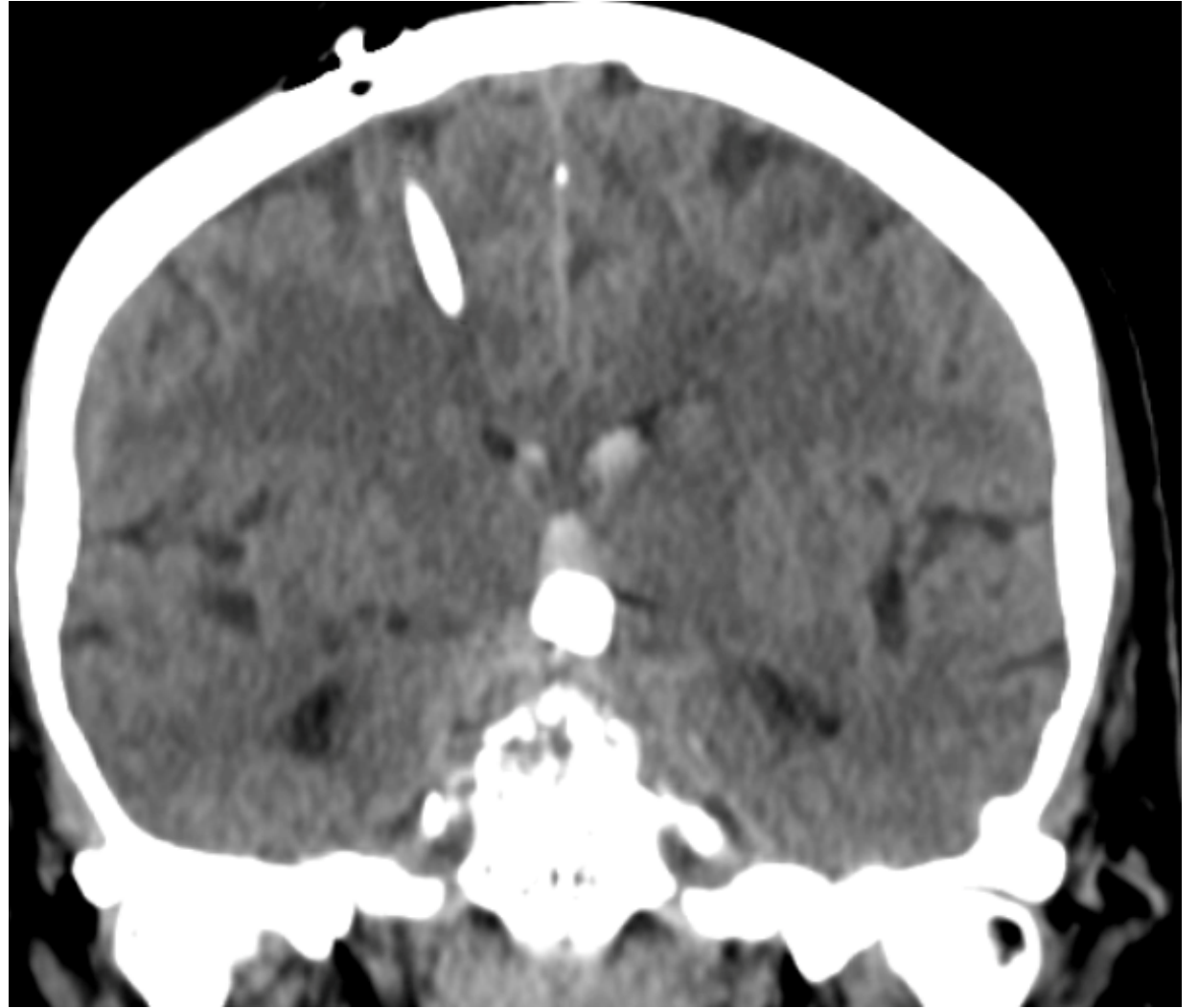

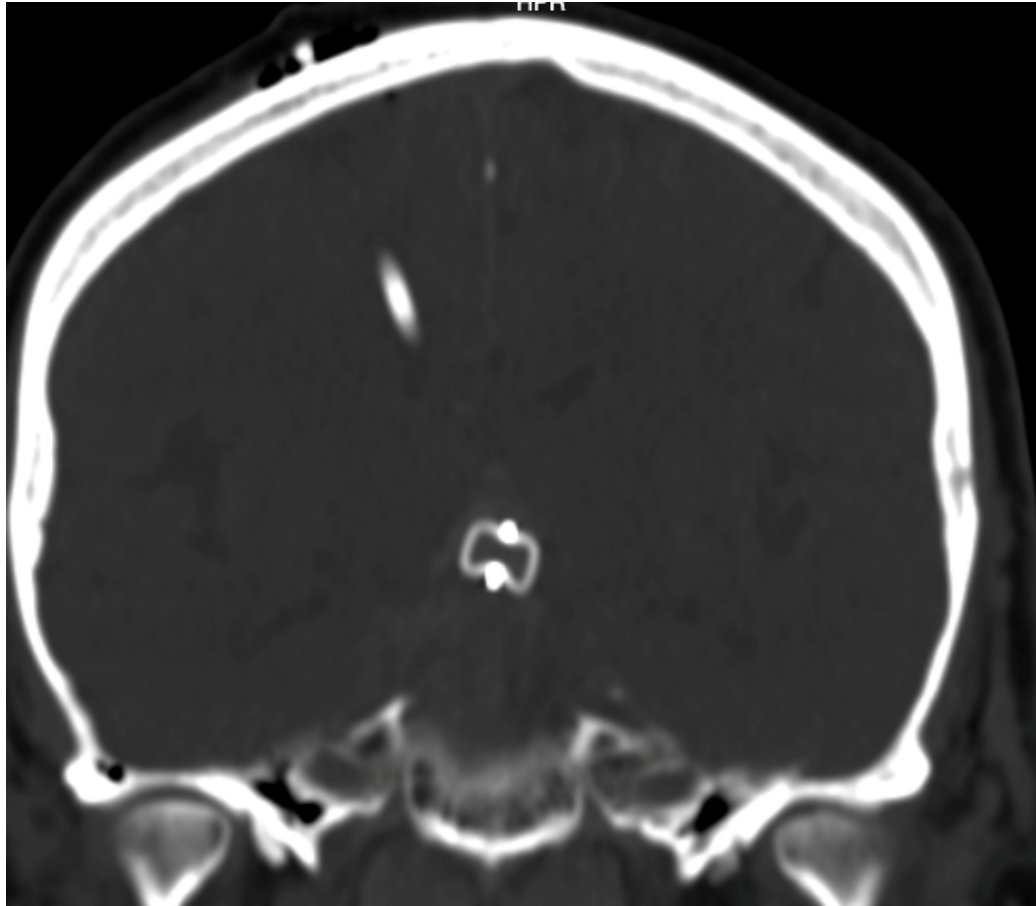

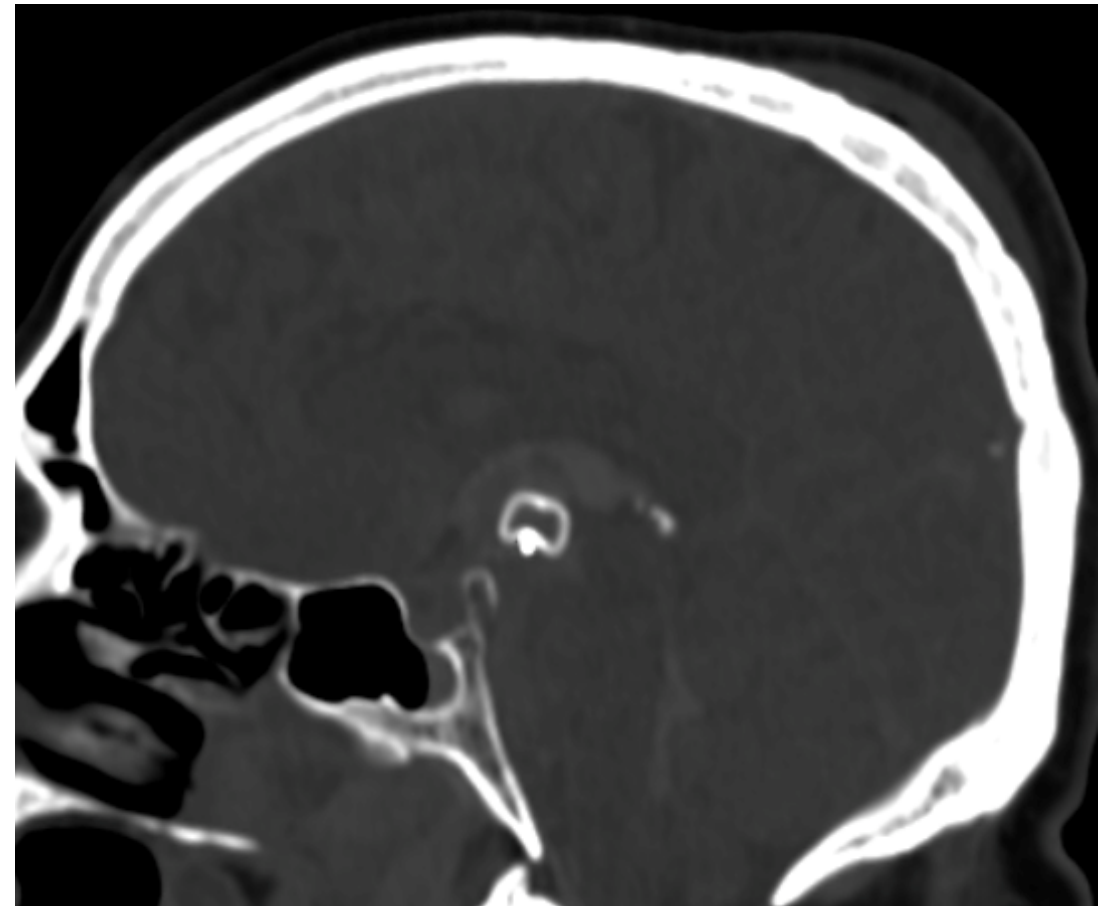

TAC DE CONTROL A LOS 3 DIAS



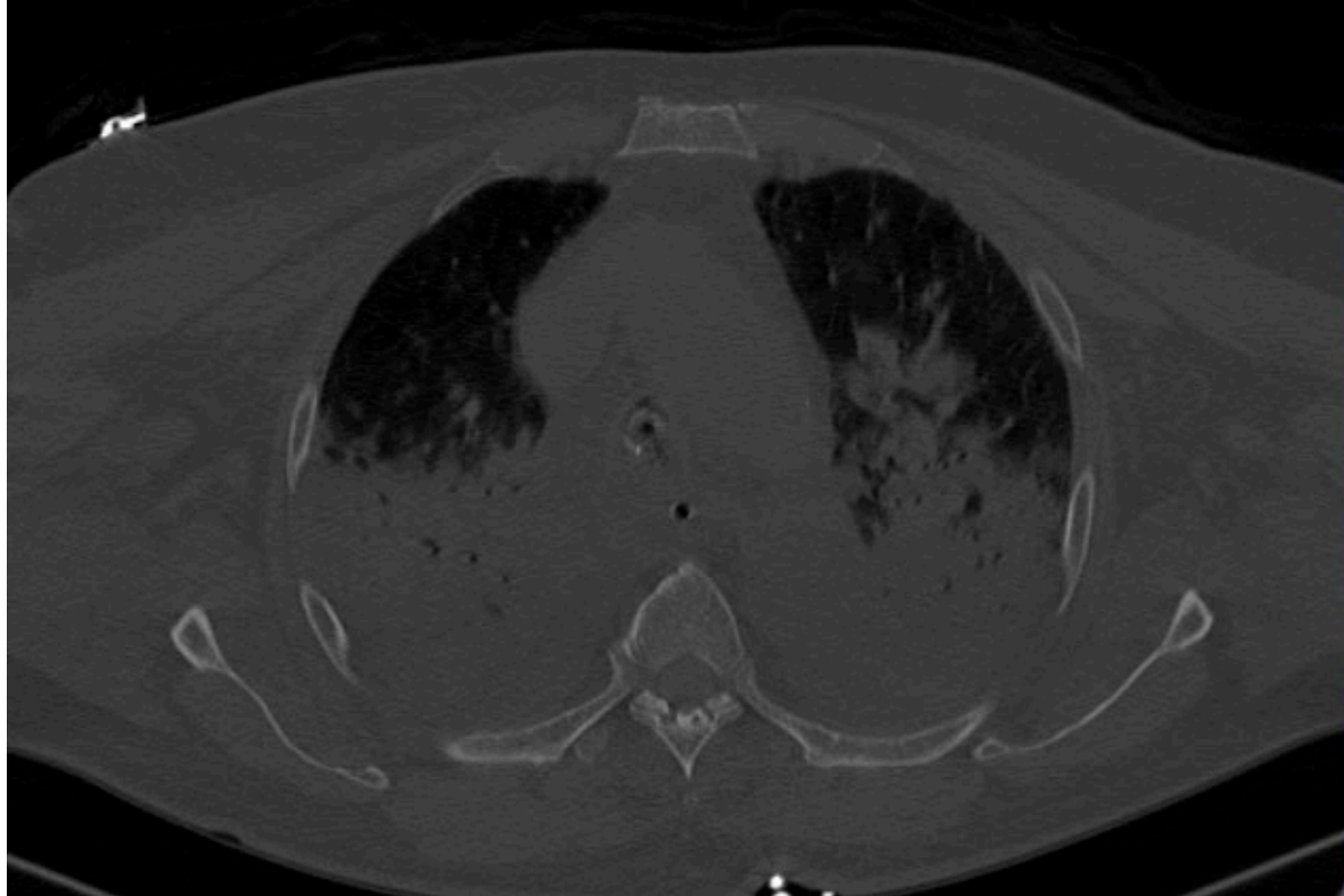

TAC DE CONTROL TORAX A LOS 7 DIAS



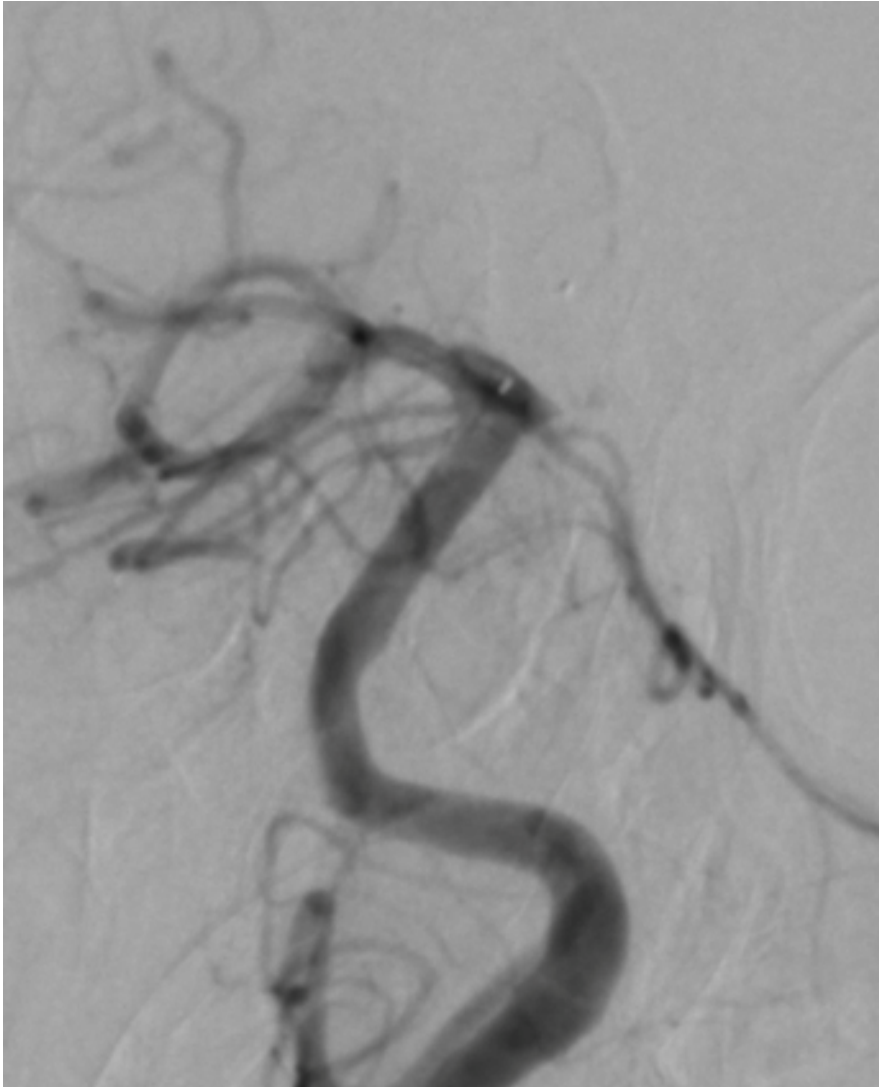

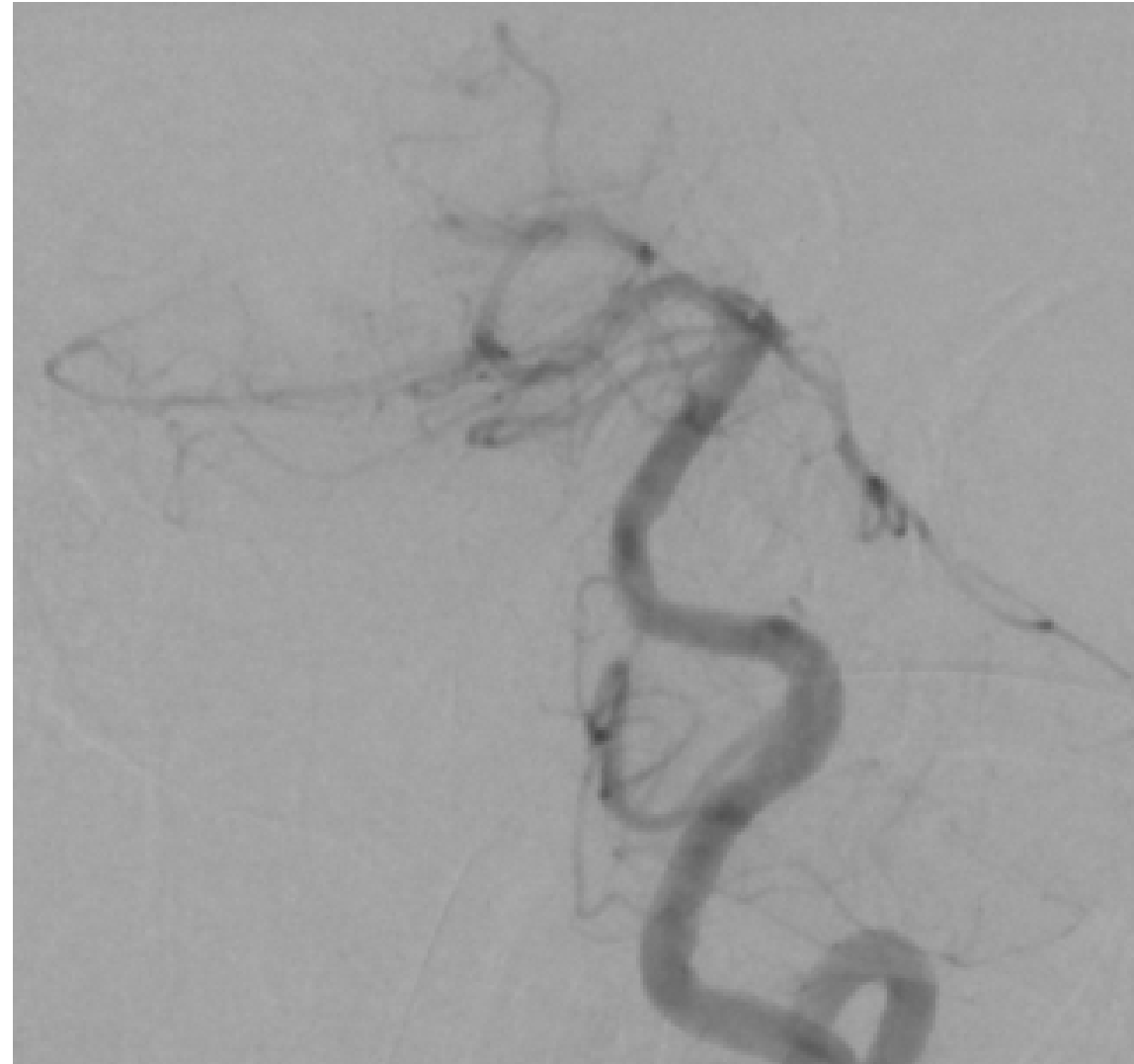

PANANGIO DE CONTROL AL MES